## CIRCLE OF WILLIS MORPHOLOGY AND CEREBROVASCULAR COMPLICATIONS IN CAROTID ATHEROSCLEROSIS

PhD thesis

# Andrea Varga MD

Basic and Translational Medicine Doctoral School Semmelweis University





Supervisor: Péter Banga, MD, PhD Official reviewers: Sándor Nardai, MD, PhD Dávid László Tárnoki, MD PhD Head of the Complex Examination Committee: Péter Barsi MD, PhD Members of the Complex Examination Committee: Beáta Rosdy, MD PhD Lajos Kozák, MD PhD

Budapest 2021

## 1. Introduction

Reduction of blood flow due to a severe internal carotid artery (ICA) stenosis or an intraoperative cross clamping of the ICA requires compensation via other pathways to maintain sufficient perfusion of the affected vascular territory. The circle of Willis (CoW) is considered the primary collateral pathway which may allow blood supply form the contralateral ICA through the contralateral precommunicating segment of the anterior cerebral artery (A1), the anterior communicant artery (AComA) and through the ipsilateral A1. Collateral flow from the vertebrobasilar system to the obliterated ICA can be provided through the ipsilateral precommunicating segment of the posterior cerebral artery (P1) with flow reversal in the posterior communicant artery (PComA). The potential to develop these collateral pathways depends on the continuity of the CoW.

The CoW has been widely investigated showing substantial individual differences by the earliest non-selected post mortem studies. Selected autopsy studies found that the prevalence of absent or hypoplastic segments was increased in stroke patients as compared to normal subjects. Discontinuity of the CoW in patients with symptomatic ICA stenosis was associated with higher risk of transient ischemic attack (TIA) and ischemic stroke. Subjects with high-grade ICA stenosis or occlusion with nil or one ipsilateral collateral vessel had a higher likelihood of stroke when compared to patients with two functional ipsilateral collaterals. The majority of imaging studies showed higher prevalence of hypoplastic or absent CoW segments (1, 2).

Carotid endarterectomy (CEA) is a frequent vascular surgical procedure with low reported complication rates. Cross-clamping during CEA may result in cerebral ischemia, which can be prevented by shunt usage. Those CEA patients who have collaterals supplying the operative side are less prone to perioperative stroke or intolerance to cross clamping (3).

Although several articles addressed the CoW anatomy using different imaging modalities, only a few reports have been published with the use of multi-detector computerized tomography (CT) angiography (CTA), in particular focusing on patients with ICA stenosis. The impact of multiple incompleteness of the CoW has not been thoroughly studied either. CTA could be incorporated in an imaging-based prediction model for prevention of unnecessary shunting, while establishing more precise indications of shunting for non-routine shunt-user vascular surgeons.

## 2. Aims

1) Assessing the prevalence of anatomical variants of the CoW which may hamper collateral supply in a cohort of 544 CEA subjects compared to 196 controls.

2) Correlating these variants with cerebral ischemia proved by cerebral CT or magnetic resonance imaging (MRI).

3) Determining the reproducibility of CTA in CoW assessment.

4) Evaluating the impact of an incomplete CoW with an isolated MCA (iMCA) on immediate neurological events (INE) after CEA.

Aims 1)-3) were referred as radioanatomical, whereas aim 4) as clinical approach.

## 3. Methods

### 3. 1. Study group

After approval from the Institutional Review Board (IRB) was obtained (216/2016), we retrospectively analyzed the data of our registry from the Heart and Vascular Center of Semmelweis University. We recruited all CEA patients from January 2013 to November 2015. Eligibility to CEA was stated as ICA stenosis of >70% (in exceptional cases >50%) for symptomatic or ICA stenosis of >70% for asymptomatic subjects (Class I, Level of Evidence A). ICA stenosis severity was established according to the North American Symptomatic Carotid Endarterectomy Trial (NASCET) method. Symptomatic ICA stenosis was defined as history of stroke, amaurosis fugax or TIA involving the ipsilateral ICA territory and in the period of 180 days prior to CEA. Patients with a disabling stroke due to large infarcts were not subjected to carotid revascularisation. Patients without adequate preoperative CTA to evaluate the CoW and those who had shunting were excluded. One subject was removed from the radioanatomical study because of suboptimal preoperative imaging quality, but for the important outcome in this particular case the patient was included in the clinical study, explaining the difference in patient numbers (544 vs 545). The patient's CoW was assessed on the postoperative CTA, which was performed to check the patency of the operated ICA, since he had a major stroke after CEA.

### 3. 2. Eversion endarterectomy of the carotid arteries

All CEAs were performed under general anaesthesia without specific neuromonitoring. Technical success was considered when the plaque removal and the arterial wall reconstruction was achieved with <30% residual stenosis. Intra-arterial shunting was rare and based on the individual decision of the operating surgeon. Shunting was performed when the carotid lesion was too high for eversion, or in case of a relatively large acute brain infarct, or with multiple supra-aortic occlusions.

## 3. 3. Brain CT and carotid CTA Examinations

All examinations were performed on a 256-detector scanner (Brilliance iCT 256, Philips Healthcare). Brain CT was followed by CTA from the aortic arch to the vertex. Bolus tracking technique was used with 50 ml of iodinated contrast agent (Iomerone 400, Bracco) followed by a 40 ml saline bolus, both injected at 5 ml/s. Continuous sections were reconstructed with 0.67 mm slice thickness and 512×512 matrix using hybrid iterative reconstruction technique (iDose, Philips Healthcare). Images were evaluated on a dedicated workstation (IntelliSpace Portal, Philips Healthcare).

The CT and CTA assessment was carried out by two skilled radiologists (R1 with 13 years; R2, with 8 years of experience).

### 3. 4. CTA assessment of the supraaortic arteries

The grade of the ICA stenosis was determined on CTA using a dedicated software provided by the vendor (Advanced Vascular Analysis, Philips Healthcare) according to the following formula:

%ICA stenosis = (1-[narrowest ICA diameter/diameter normal cervical ICA]) x 100The vertebral arteries were regarded as normal (diameter of >1 mm), hypoplastic/stenotic (<1 mm or <1/3 of the contralateral vertebral artery; or having a stenosis of >70%), occluded/absent.

### 3. 5. Assessment of the CoW

### 3. 5. 1. Anatomy of the CoW

Each individual segment was scored as normal (diameter  $\geq 0.8$ mm), hypoplastic (<0.8mm) or non-visualized. We considered the AComA as patent if the junctions of the A1 and the postcommunicant segments were in close contact and, therefore, not separable from each other on CTA. The communication of the PComA with both the ICA and the posterior cerebral artery had to be visualized for defining the PComA.

The anterior and two posterior semicircles of the CoW were classified as complete (all segments  $\geq 0.8$ mm), hypoplastic (any of the components hypoplastic) or incomplete (any of the segments non-visualized). For the anterior semicircle, both A1 segments and the AComA were evaluated, since all vessels should be sufficiently developed to allow collateral supply from the contralateral to the ipsilateral ICA. For the posterior semicircles, the P1 segment and the PComA were assessed on either side.

We placed emphasis on the anatomy of the anterior and ipsilateral posterior semicircles, which provide collaterals to the cross-clamped ICA on the surgical side. **Fig. 2.** The new terminology of isolated middle cerebral artery (iMCA) was initiated in case of incompleteness of both the anterior and ipsilateral posterior semicircles.

### 3. 5.2. Reclassified CoW groups

Four CoW groups were created as follows: I) not/minimally compromised CoW: complete or only one hypoplasia; II)  $\geq 2$  hypoplastic segments; III) 1 non-visualized segment; IV) severely compromised CoW:  $\geq 2$  non-visualized segments.

## 3. 6. Reproducibility of CTA

To estimate the inter-observer agreement in defining CoW morphology on CTA, 100 randomly selected subjects' CTAs were assessed by two independent radiologists, blinded for the patient characteristics and clinical outcomes. In case of discrepancy, agreement was reached by consensus reading. Intra-observer agreement was evaluated for both observers by comparing two different reading sessions at least 2 months apart.

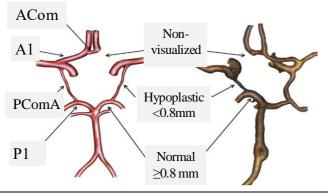

**Fig. 1.** Definition of the circle of Willis segments: normal:  $\geq 0.8$ mm; hypoplastic <0.8mm; non-visualized/absent. *AComA* = anterior communicating artery; *A1* = precommunicating segment of the anterior cerebral artery; *PComA* = posterior communicating artery; *P1* = precommunicating segment of the posterior cerebral artery.

## 3. 7. Radioanatomical approach

## 3. 7. 1. Control group

Having reviewed all carotid CTAs from January 2014 to November 2017, we identified all subjects with either negative CTA or minor/mild carotid atherosclerosis to provide a sex-matched control group.

### 3. 7. 2. Brain CT assessment in the patient group

Any detectable ICA territory infarct on the side of surgery evidenced by CT hypoattenuation was considered as a positive CT regardless of the infarct's features (acute, subacute or chronic; territorial, lacunar or watershed). **Fig. 2.** The lack of infarct in the corresponding ICA territory was classified as a negative CT result.

## 3. 7. 3. Brain MRI examinations

72 brain MRIs were performed in our center (IRB approval number *169/2015*), between January 2016-May 2017, one day before CEA on a 1.5T MR scanner (Achieva1.5, Philips Healthcare). The diffusion weighted imaging (DWI), fluid-attenuated inversion recovery (FLAIR) sequences were evaluated on a picture archiving and communication system workstation (IMPAX 6.5.2, AGFA Healthcare). An experienced neuroradiologist (R1) reviewed the MRIs and recorded all ipsilateral recent infarcts on DWI and old infarcts on FLAIR. All subjects had a CTA to determine CoW anatomy.

## 3. 8. Clinical approach

### 3. 8. 1. Outcome measures

The primary outcome was an INE, including any TIA or stroke immediately after CEA. Stroke was defined as an acute neurological event with focal symptoms, lasting for  $\geq$ 24 hours, consistent with focal cerebral ischemia, assessed by the modified Rankin scale by an independent neurologist on the first postoperative day. TIA was defined as a brief episode of neurological dysfunction caused by focal brain or retinal ischemia lasting  $\leq$ 24 hours and without evidence of acute infarction. Upon INE urgent Duplex ultrasound was performed to exclude ICA occlusion. In case of a patent ICA, brain CT with carotid CTA was done to exclude embolisation or treatable intracranial bleeding. At 4-6 days, the brain CT was repeated to reveal any new ischemic lesions.

Early secondary outcomes were defined as any significant events during the hospital stay. Recorded events were in-hospital stroke, myocardial infarction and death.

### 3. 9. Statistical analysis

All statistical analysis was performed using the SPSS software (SPSS v.23; IBM Corp., Armonk, NY) according to the reporting standards of the Society of Vascular Surgery. Continuous variables were expressed as mean  $\pm$  standard deviation (SD), or median  $\pm$  range, as appropriate. Categorical variables were expressed as counts and percentages. Distributions were given according to the three different approaches to classify the CoW.

### 3. 9. 1. Radioanatomical approach

Bivariate association analysis was performed using the ANOVA for continuous variables or  $\chi 2$  test for categorical variables. All variables that were significantly different between the study patients and controls at bivariate analysis were entered into multivariate logistic regression analysis for ordinal data. In the  $\chi 2$  test used for brain CT and MRI analysis p $\leq$ 0.05 was considered statistically significant. Yates correction was applied in the MRI analysis. Intra-observer and inter-observer agreement was estimated using the Cohen  $\kappa$  statistics. Cohen's  $\kappa$  values were interpreted as: 0.81–1.00, excellent; 0.61–0.80, good.

## 3. 9. 2. Clinical approach

Fisher exact test or Pearson  $\chi^2$  test for categorical variables, Mann–Whitney U test for ordinal variables were used, as appropriate. Two sample t-test was applied for continuous variables. Uni- and multivariate logistic models were used to predict INE. The threshold of significance was p $\leq 0.05$ .

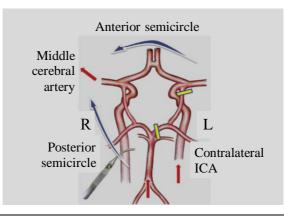

Fig. 2. The circle of Willis. The anterior semicircle was defined from the contralateral to the ipsilateral internal carotid artery (ICA), the posterior semicircle from the ICA to the basilar artery.

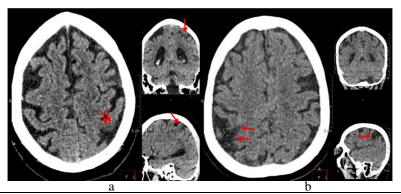

**Fig. 3.** Multiplanar reformats of unenhanced brain CTs. **a**) Subtle left postcentral hypodensity corresponding to a recent left middle cerebral artery (MCA) infarct (arrows). **b**) Marked hypodensity in the postcentral region, contributable to a chronic right MCA infarct (arrows).

## 4. Results

## 4. 1. Radioanatomical approach

## 4. 1. 1. Characteristics of the radioanatomical study group

From 902 consecutive CEA patients in the study period, we initially excluded 4 subjects due to shunt usage plus ICA patching. Further exclusion criteria were i) poor image

quality (21/898, 2%), ii) missing or incomplete CTA (302/898, 34%), iii) shunting during CEA (3/898, 0.3%) or the combination of the previous two criteria (28/898, 3%). Altogether 358 patients were excluded (40%) from the radioanatomical study. The remaining 544 study subjects were analyzed (331 males, mean age 69 $\pm$ 8 years, range 44–90 years). Of them, 205 (38%) had symptomatic ICA stenosis, including 59 patients (11%) with previous minor stroke, 25 (5%) with amaurosis fugax and 121 (22%) with TIA. The 3 subjects with stenosis of <70% were all symptomatic. The demographics and co-morbidities of the 544 study subjects and 196 controls are summarized in **Table 1**.

### 4. 1. 2. Brain CT analysis in the study group

Of 544 study patients, 398 (73%) patients had a negative brain CT. The remaining 146 (27%) had a recent or old cerebral infarct in the territory of the operated ICA. 13% in group I); 16% in group II); 29% in group III); 42% in group IV). **Table 2.** The prevalence of brain ischemia was significantly higher in patients in group IV) as compared to groups I)-III) (p=0.002). As according to guidelines, disabling stroke with a large acute brain infarct is a contraindication to CEA, we have not found a major recent infarction in any of our study patients.

## 4. 1. 3. Analysis of the CoW in the study group

### 4. 1. 3. 1. Analysis of all individual CoW segments

The number and frequency of normal, hypoplastic or non-visualized segments are presented in **Table 3**. Non-visualization of PComA (41%), hypoplasia of AComA (28%) and hypoplasia of PComA (25%) were the most frequent variants.

#### 4. 1. 3. 2. Analysis of the anterior and posterior semicircles of the CoW

The variants of the anterior part fell into 5 types, while the posterior part of the CoW demonstrated higher variability and was classified into 16 groups (mirror configurations were not considered as separate entities). The most common variants in the posterior semicircle were bilateral PComA non-visualization (21%), combined non-visualization of one PComA and hypoplasia of the other PComA (17%), unilateral non-visualized PComA (12%), and unilateral PComA hypoplasia (12%) The most common variant of the anterior CoW was single AComA hypoplasia (26%).

#### 4. 1. 3. 4. Correlation analysis in the study group

Association of CoW configurations and clinical data are detailed in **Table 2.** Groups II), III) and IV) together represented 86% (466/544) of our patient population.

Unilateral stenosis of 90-99% was the most frequent in all the four CoW configurations, ranging from 44% to 61%. Notably, high carotid stenosis scores (bilateral stenosis of  $\geq$ 90%, stenosis of 70-99% on the side of surgery plus occlusion on the other side) were the least frequent in group IV). Considering each CoW segments, stenosis of the operated ICA was correlated only with the ipsilateral A1 (p<0.001). Hypoplastic/non-visualized ipsilateral A1 was detected in 81/370 (22%) of patients with an ICA stenosis

of  $\geq$ 90% while only in 14/174 (8%) of patients with a stenosis of <90%. The percentage of smokers was the lowest in patients with severely compromised CoW. The other comparisons showed no significant difference.

Considering the anterior and two posterior semicircles of the CoW (bottom part of **Table 3**), the frequency of normal, hypoplastic, incomplete anterior part was 47%, 41%, and 12%, respectively. The percentages of normal, hypoplastic, incomplete posterior semicircles were 22%, 32%, and 46%. Only 19/544 patients (3.5%) had an entirely complete CoW with all segments  $\geq 0.8$  mm.

Examples of CoW groups I)-IV) are shown in **Fig. 4.a-d**).

	Study subjects (n=544)	Controls (n=196)	p-value
Demographics			
Male gender	331 (61%)	117 (60%)	0.777
Mean age $\pm$ SD (years)	$69\pm8$	66±11	< 0.001
Symptomatic	205 (38%)	-	
Cardiovascular risk factors, N (%)		Data available in 173	
Hypertension	500 (92%)	110 (64%)	< 0.001
Cigarette smoking	175 (32%)	16 (9%)	< 0.001
Hyperlipidemia	234 (43%)	49 (28%)	0.001
Coronary artery disease	170 (31%)	30 (17%)	< 0.001
Chronic pulmonary disease	53 (10%)	13 (8%)	0.377
Chronic kidney disease (Stage IIIb-V)	16 (3%)	6 (3%)	0.726
Diabetes mellitus	203 (37%)	32 (18%)	< 0.001
CoW groups N (%)			
Group I)	78 (14%)	55 (28%)	
Group II)	97 (18%)	52 (27%)	< 0.001
Group III)	191 (35%)	55 (28%)	<0.001
Group IV)	178 (33%)	34 (17%)	

**Table 1.** Demographics, co-morbidities and different configurations of the circle of

 Willis in 544 study subjects and 196 controls

CoW = circle of Willis; SD = standard deviation

**Table 2.** Association of circle of Willis configurations and demographics, cardiovascular risk factors and prevalence of brain ischemia

Variable	<b>Group I</b> ) Complete CoW or 1 hypoplasia (n = 78)	Group II) ≥2 hypo- plasia (n = 97)	<b>Group III</b> ) 1 non- visualized segment (n = 191)	Group IV) $\geq 2$ non- visualized segments (n = 178)	р
Demographics					
Male gender, N (%)	48 (62%)	51 (53%)	121 (63%)	111 (62%)	0.32
Age $\pm$ SD (years)	$68\pm9$	$67\pm8$	$69\pm8$	$70\pm 8$	0.11
Symptomatic, N (%)	21 (27%)	38 (39%)	68 (36%)	78 (44%)	0.07
Cardiovascular risk fa	ctors, N (%)				
Hypertension	70 (90%)	89 (92%)	175 (92%)	166 (93%)	0.81
Cigarette smoking	26 (33%)	39 (40%)	73 (38%)	37 (21%)	0.001
Hyperlipidemia	41 (48%)	41 (42%)	77 (40%)	75 (44%)	0.32
Coronary artery disease	34 (44%)	31 (32%)	52 (27%)	53 (30%)	0.07
Chr. pulmonary disease	9 (9%)	14 (14%)	19 (10%)	11 (7%)	0.29
Chr. kidney disease (IIIb-V)	2 (2%)	5 (5%)	4 (2%)	5 (3%)	0.47
Diabetes mellitus	26 (32%)	36 (37%)	69 (36%)	72 (42%)	0.71
Brain CT N (%)					
Negative 398 (73%)	61 (15%)	74 (19%)	151 (38%)	112 (28%)	0.002*
Positive 146 (27%)	19 (13%)	24 (16%)	42 (29%)	61 (42%)	0.002*

chr = chronic; *contralat*. = contralateral; *ICA* = internal carotid artery; *SD* = standard deviation

 $^{*}\chi^{2}$  test between pooled Groups I-III) versus Group IV)

### 4. 1. 4. Reproducibility of the CTA

The inter-observer agreement of CTA in the assessment of AComA was good ( $\kappa$ =0.75) while the intra-observer agreement was excellent ( $\kappa$ =0.84 for R1 and  $\kappa$ =0.96 for R2). The inter-observer ( $\kappa$ =0.82–0.92) and intra-observer ( $\kappa$ =0.84–1.0) agreement for both readers were excellent for all other segments.

We evaluated 3808 ( $544\times7$ ) segments altogether and encountered 212/3808 interobserver discrepancies (5.5%), mainly 98/212 for the PComA (46%) and 60/212 (28%) for the AComA. These were mostly one-category discrepancies (hypoplasia versus normal/non-visualization) in 196/212 (92.5%). Final agreement was reached by consensus reading.

## 4. 1. 5. Characteristics of the radioanatomical control group

Data of 196 control subjects were analysed (117 males, mean age  $66\pm11$  years, range 37-93 years). The indication for CTAs was: 1) positive ultrasound scan with mild-moderate carotid artery stenosis on CTA (30%); 2) brachiocephalic/subclavian artery stenosis or aneurysm (14%); diagnostic work-up before cardiac surgery/intervention (14.5%); or 4) vascular intervention/surgery (7.5%); 5) neurology referral (29%); 6) carotid artery dissection (2%); 7) neck tumour (2%); and 8) vascular malformation (1%). Further details are reported in **Table 1**.

### 4. 1. 6. Analysis of the CoW of the radioanatomical control subjects

#### 4. 1. 6. 1. Analysis of All Individual Segments

Hypoplasia of PComA (31%), non-visualization of PComA (28%) and hypoplasia of AComA (20%) were the most frequent variants in controls. **Table 3**. Non-visualization of the A1 segment and AComA was rare, 4/392 (1%) and 1/196 (0.5%).

#### 4. 1. 6. 2. Analysis of the anterior and posterior semicircles of the CoW in controls

The most common variants in the posterior part of the CoW were unilateral PComA hypoplasia (22%), bilateral PComA hypoplasia (21%), bilateral PComA non-visualization (16%), combined non-visualization of one PComA and hypoplasia of the other PComA (15%) and unilateral PComA non-visualization (12%). The most common variant of the anterior CoW was AComA hypoplasia (20%).

Considering the anterior and two posterior semicircles of the CoW (bottom part of **Table 3**), the frequency of normal, hypoplastic, incomplete anterior parts was 73%, 24%, and 3%, respectively; 31%, 39%, and 29% for the posterior semicircle. Of 196 control subjects, 21 (11%) had an entirely complete CoW.

### 4. 1. 7. Comparison of the patients and controls

Groups I), II), III) and IV accounted for 28%, 27%, 28% and 17% of control subjects; whereas in study patients the percentages were 14%, 18%, 35% and 33%. **Table 1**. The difference between study patients and controls was statistically significant (p<0.001). The bivariate analysis (**Table 1**.) found, that the study patients and the controls were significantly different in terms of five cardiovascular risk factors and coronary artery disease (p<0.001). However, by multivariate logistic regression analysis ICA stenosis was the only independent predictor of CoW morphology (p<0.001). Except from hypoplasia of PComA and P1, all other variants had lower percentages in controls as compared to patients. The analysis of each CoW segment and the anterior/posterior semicircles confirmed a significantly higher rate of hypoplasia or non-visualization (p≤0.008) in the study group versus controls except for the P1 (**Table 3**).

	study subjects (n=544)			controls (n=196)			p*
Segment/ Semicircle	Normal	Hypoplasia	Non-visua- lization	Normal	Hypoplasia	Non-visua- lization	
AComA (n)	369 (68%)	154 (28%)	21 (4%)	155 (79%)	40 (20%)	1 (<1%)	0.003
A1 (n x 2)	964 (89%)	81 (7%)	43 (4%)	380 (97%)	8 (2%)	4 (1%)	< 0.001
PComA (n x 2)	366 (34%)	275 (25%)	447 (41%)	161 (41%)	121 (31%)	110 (28%)	0.008
P1 (n x 2)	948 (87%)	81 (7.5%)	59 (5.5%)	354 (90%)	33 (8%)	5 (1%)	0.098
Anterior semicircle (n)	257 (47%)	223 (41%)	64 (12%)	143 (73%)	48 (24%)	5 (3%)	< 0.001
Post. semi- circle (n x 2)	234 (22%)	351 (32%)	503 (46%)	123 (31%)	154 (39%)	115 (29%)	< 0.001

 Table 3. Number (frequency) of normal, hypoplastic, non-visualized/incomplete

 individual segments, anterior and posterior semicircles of the circle of Willis

AComA = anterior communicating artery; AI = precommunicating segment of the anterior cerebral artery; PComA = posterior communicating artery; PI = precommunicating segment of the posterior cerebral artery; *post*. = posterior. \*Comparison of study subjects and controls, pooling hypoplasia and non-visualization versus normal

### 4. 1. 8. Brain MRI study

Brain MRI has been performed in 72 cases (45 males, mean age 66±9). On CTA 46 out of 72 patients (64%) had an incomplete CoW (with  $\geq$ 1 non-visualized segments), only 26/72 (36%) had a complete CoW (with normal or hypoplastic segments).

With incomplete CoW we detected 11 subjects with recent infarcts on DWI, and 16 patients with late subacute/chronic infarcts on FLAIR (11/46, 24% and 16/46, 35%, respectively). With complete CoW the number of subjects with acute and late subacute/chronic infarcts was 2 and 6, respectively (2/26, 8% and 6/26, 23%).

The prevalence of brain ischemia (recent + old) was significantly higher (p=0.04 with Yates correction) in subjects with incomplete CoW (59%) as compared to complete (normal or hypoplastic) CoW (31%). The rate of ipsilateral recent ischemic lesions alone was three times higher in incomplete CoW (24%) relative to complete CoW (8%). Nevertheless, this difference was not significant (p=0.09).

### 4. 2. Clinical approach

### 4. 2. 1. Characteristics of the clinical study group

We included 545 patients in the clinical study, 332 males, mean age 69±8 years, range 44–90 years). One patient's CEA was unsuccessful (as detailed below) and he suffered

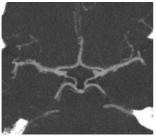

a) Complete CoW (Group I)

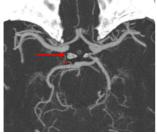

c) Group III). Non-visualized right PComA. The filiform contrast filled structure is the vein of Rosenthal (red star)

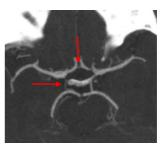

b) Hypoplasia of the AComA, right PComA (Group II)

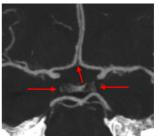

d) (Group IV). Non-visualized communicant arteries.

**Fig. 4a-d).** Thick slab maximal intensity projection reformats from CT angiographies illustrating the 4 groups of the circle of Willis. The hypoplastic or non-visualized segments are indicated with long arrows. AComA = anterior communicating artery; CoW = circle of Willis; PComA = posterior communicating artery

a major stroke. Although his preoperative CTA was suboptimal for CoW assessment, the CoW could be studied on the postoperative CTA performed to check ICA patency. The excluded and included subjects, the preoperative and postoperative variables are detailed in **Table 4**.

Intra-arterial shunting was rare (31 and the primarily excluded 4 cases) and based on the individual decision of the vascular surgeon. In 8 cases long calcified ICA plaques were found, too high for eversion. 10 patients had a recent stroke with established ischemic infarcts, 4 had contralateral ICA occlusion. For the remaining cases the cause of shunting was not known. 15 patients had a bilateral reconstruction (the second operation 3-82 weeks apart the first).

Demographics and cardiovascular risk factors of study subjects with and without INE are presented in **Table 5**.

### 4. 2. 2. Surgical procedural details

The CEA was technically successful in 99% of cases. The average carotid clamping time was  $25\pm9$  minutes. Plaque removal with the eversion technique was unsuccessful in one case. Polytetrafluoroethylene interposition between the common carotid and the endarterecomized internal carotid arteries was performed, which occluded immediately. Several thrombectomies were attempted with no success. The patient suffered immediate stroke, remained unconscious and later passed away. 3 further CEA subjects had successful primary reconstruction and were asymptomatic after the operation, but later (within the first 24 hours) their ICA occluded resulting in a neurologic event.

### 4. 2. 3. Mortality and major adverse events

Only the patient, with unsuccessful CEA discussed above, died in the early postoperative period (0.2%). Two patients suffered myocardial infarction (0.4%), both were treated with successful coronary intervention. Reoperation was needed in 20 cases (3.7%), haematoma evacuation in 17 (3.1%), thrombectomy in one (0.2%), and reocclusion followed by polytetrafluoroethylene interposition in two (0.4%). The ischemic events are detailed further below.

**Table 4.** Excluded and included study subjects with preoperative variables and early outcomes (stroke, immediate stroke, immediate transient ischemic attack and mortality) of the clinical study

Preoperative variables	missing imaging n=302	poor image quality n=20 $n=21^{\text{¥}}$	shunting± poor quality n=35	excluded total <b>n=357</b> <i>n=358</i> <sup>¥</sup>	included n=545 <i>n=544</i> <sup>¥</sup>	р
Symptomatic	103 (34%)	2 (10%)	16 (46%)	121 (34%)	205 (38%)	0.28
Contralateral occlusion	20 (7%)	0	4 (11%)	24 (7%)	35 (6%)	0.86
Early						
outcomes						
All stroke	4 (1%)	0	1 (3%)	5 (1.5%)	12 (2%)	0.46
Immediate stroke	1(<1%)	0	1 (3%)	2 (<1%)	8 (1.5%)	0.33
Immediate TIA	6 (2%)	0	0	6 (2%)	12 (2%)	0.63
Death	0	0	0	0	1(<1%)	1.0

*TIA* = Transient Ischemic Attack

The differences between the clinical and radioanatomical studies are in bold italic typeset. For details refer to text.

<sup>¥</sup>Exclusions and final study cohort of the radioanatomical study.

#### 4. 2. 4. Immediate postoperative neurologic events

Of the 545 cases, eight immediate strokes and 12 TIAs were diagnosed immediately after CEA (overall 20 INEs). We entered our data in a binary logistic regression model including hypertension, smoking, diabetes mellitus, hyperlipidemia, carotid clamping time, ipsilateral ICA stenosis of  $\geq$ 90%, contralateral ICA stenosis of  $\geq$ 90%, symptoms 180 days before surgery, and iMCA. The model revealed a significant difference (p=0.001; -2LL=137.56; Nagelkerke R<sup>2</sup>=0.18), iMCA being an independent predictor of INE (odds ratio (OR): 11.12; 95% confidence interval (CI): 3.57-35.87; p<0.001). Apart from iMCA, only symptomatic ICA stenosis showed a significant association with INE (OR: 3.34; 95% CI: 1.19-9.73; p=0.02). The other parameters were non-significant. **Table 6.** 

### 4. 2. 5. Relation of CoW configuration and neurologic events

62 subjects out of 545 (12%) had a normal anterior semicircle and a normal ipsilateral posterior semicircle, including 19 subjects with a fully normal CoW (3.5%). Among these patients only one INE (stroke) was detected (1.5%).

268 patients had a hypoplastic or non-visualized segment either in the anterior (72) or the posterior semicircle (196), whereas the other semicircle was complete. Out of these 268 subjects with one affected semicircle, only three suffered INE (two strokes, one TIA); the posterior semicircle was incomplete in all these cases. The statistical analysis showed no significant difference (p=0.57) in INE between the patients with complete ipsilateral semicircles (1/62) versus those with one affected semicircle (3/268).

The difference became significant (p<0.001) when both the anterior and the ipsilateral posterior semicircles were affected having hypoplastic and/or non-visualized segments at the same time (215 subjects). Among these 215 patients we encountered 16 INEs (5 strokes and 11 TIAs). Out of those 34 patients with an iMCA (incompleteness of both semicircles) two had a stroke and six suffered TIA (8 INEs in total; 23.5%), which is a significantly higher rate (p<0.001), when compared with the 8 INEs (3 strokes, 5 TIAs) in the remainder of patients with two affected semicircles (8/181; 4.4%).

Out of the three patients with early postoperative stroke due to ICA reocclusion, two had a normal anterior semicircle with a hypoplastic posterior semicircle. The third patient had hypoplasia both in the anterior and posterior semicircles.

The CoW configurations of the detailed subgroups are presented in Table 7.

### 4. 2. 6. Configurations of the isolated middle cerebral artery

Seven types of iMCA configurations were found. The most frequent type was combined non-visualization of the AComA and that of the ipsilateral PComA (12/34, 35%), followed by non-visualized ipsilateral A1 and PComA (11/34, 32%), non-visualized contralateral A1 and ipsilateral PComA (4/34, 12%), finally non-visualized ipsilateral A1 and P1 segments (4/34, 12%). **Fig. 5** shows the graphical illustrations of these configurations.

**Table 5.** Demographics, cardiovascular risk factors, anatomic and procedural characteristics in 545 patients without or with immediate neurologic event following carotid endarterectomy

Variable	no INE n=525	INE n=20	р
Male gender N (%)	322 (61%)	9 (45%)	0.22
$Age \pm SD$ (years)	$69 \pm 8$	$72 \pm 8^{'}$	0.14
Symptomatic N (%)	192 (37%)	13 (65%)	0.02
Cardiovascular risk factors N (%)			
Hypertension	482 (92%)	19 (95%)	1.0
Cigarette smoking	171 (33%)	5 (25%)	0.64
Hyperlipidemia	224 (43%)	10 (50%)	0.67
Coronary artery disease	167 (32%)	3 (15%)	0.14
Chronic pulmonary disease	52 (10%)	1 (5%)	0.71
Chronic kidney disease (stage IIIB to V)	16 (3%)	0	1.0
Diabetes mellitus	197 (38%)	6 (30%)	0.65
Anatomic and procedural characteristics			
Cross-clamping time (min), median (range)	24 (11-90)	25 (13-98)	0.85
Ipsilateral carotid artery stenosis N (%)			
<90%	165 (31%)	10 (50%)	0.13
90-100%	360 (69%)	10 (50%)	
Contralateral carotid artery stenosis N (%)			
<90%	474 (90%)	19 (95%)	0.71
90-100%	51 (10%)	1 (5%)	

*INE* = immediate neurologic event; *SD* = standard deviation

**Table 6.** Logistic regression model to test demographic data, anatomic and procedural variables for immediate neurologic events

Variable	OR	95% CI	р
Age	1.03	0.98-1.11	0.35
Symptomatic	3.34	1.19-9.73	0.02
Cardiovascular risk factors			
Hypertension	1.20	0.14-10.76	0.89
Cigarette smoking	0.87	0.27-2.94	0.82
Hyperlipidemia	2.28	0.81-6.40	0.12
Coronary artery disease	0.41	0.10-1.62	0.19
Diabetes mellitus	1.29	0.42-3.70	0.68
Anatomic and procedural characteristics			
Cross-clamping time	0.95	0.86-1.03	0.67
Ipsilateral internal carotid artery stenosis ≥90%	0.52	0.05-4.81	0.60
Contralateral internal carotid artery stenosis ≥90%	0.59	0.20-1.52	0.26
iMCA	11.12	3.57-35.87	<0.001

CI = Confidence interval; *iMCA* = isolated middle cerebral artery; OR = odds ratio

•	No INE	INE	р
Semicircles	N=525	N=20	-
Complete anterior + ipsilateral posterior	61 (12%)	1 (5%)	0.72
Entirely complete CoW (all segments normal)	18 (3%)	1 (5%)	0.51
Single affected			
Hypoplasic anterior	60 (11%)	0	0.15
Incomplete anterior	12 (2%)	0	1.0
Hypoplasic ipsilateral posterior	89 (17%)	0	0.06
Incomplete ipsilateral posterior	104 (20%)	3 (10%)	0.39
Both affected			
Hypoplasic anterior + ipsilateral posterior	65 (12%)	2 (10%)	1.0
Hypoplastic anterior + incomplete ipsilateral	91 (17%)	5 (25%)	0.37
posterior			
Incomplete anterior + hypoplastic ipsilateral	17 (3%)	1 (5%)	0.50
posterior			
Incomplete anterior +incomplete ipsilateral	26 (5%)	8 (40%)	< 0.001
posterior (iMCA)			
Preoperatively symptomatic	14 (54%)	5 (63%)	1.0

 Table 7. Circle of Willis anatomy in patients with or without immediate neurologic event after carotid endarterectomy

CoW = circle of Willis; INE = immediate neurologic event, iMCA = isolated middle cerebral artery

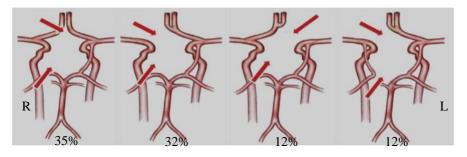

**Fig. 5.** The four most frequent configurations of the isolated middle cerebral artery (iMCA) are shown (right internal carotid artery (ICA) stenosis and cross clamping was assumed). The arrows indicate the non-visualized segments. The iMCA is considered isolated if there is non-continuity of collaterals both from the contralateral ICA (anterior semicircle) and the basilar artery (posterior semicircle). Percentages expressed from the total number of patients with iMCA (n= 34).

### 4. 2. 7. Risk factors associated with iMCA

The statistical analysis showed fewer iMCA cases in smokers (p=0.01). Fewer iMCA was found among patients with diabetes mellitus (p=0.02) or in coronary artery disease

(p=0.04). The prevalence of iMCA was higher among the preoperatively symptomatic subjects (p=0.03).

## 4. 2. 8. Rate of early postoperative strokes

In the cohort of 545 CEA patients, the overall in-hospital ischemic stroke rate was 2.2% (12/545); 3.9% (8/205) for the preoperatively symptomatic and 1.2% (4/340) for the asymptomatic patients. Of the 12 stroke cases, eight were diagnosed immediately after surgery. Early ICA reocclusion resulted in three strokes 1 to 3 hours following surgery. Two of the three patients had a major stroke, one had only minor symptoms (hand weakness). Another patient had a major stroke 6 hours after the procedure with patent ICA and brain CT/CTA confirmed MCA territory embolisation.

One intracranial haemorrhage occurred in a preoperatively symptomatic patient secondary to hypertensive crisis resulting in minor symptoms.

The in-hospital rate of major stroke was 1.9% (4/205) among the preoperatively symptomatic patients and 0.3% (1/340) in our asymptomatic group.

## 5. Discussion

To our knowledge ours is one of the most comprehensive studies on CoW morphology using a 256-detector row CT in a large cohort of CEA subjects. Our major findings are the high prevalence of compromised circles (86%), the significant difference in CoW morphology between the study and control groups, as well as the significant association of CoW configuration with brain infarcts and immediate postoperative ischemic neurologic complications in the study group.

Some of the CoW variations may predispose to ischemic events. With preoperative CTA assessment of the CoW these patients with a high risk for cross clamping ischemia can be identified. We found statistically higher odds for neurologic complications when both the anterior and ipsilateral posterior semicircles were incomplete impeding collateral recruitment towards the MCA on the side of the clamped ICA.

With contrast to MR angiography (MRA), CTA has higher spatial resolution and is not dependent on flow velocity, thereby allowing accurate documentation of vessel diameters. Although single phase CTA does not provide information about flow dynamics, we hypothesized that competent component vessels are potentially capable of supplying collateral flow.

## 5. 1. Radioanatomical approach

## 5. 1. 2. Segmental analysis of the CoW

### 5. 1. 2. 1. Non-visualization of the invidiual CoW segments

The non-visualization of any segment was more frequently reported in the cerebrovascular patients as compared to healthy subjects.

Correlating our patients' data with imaging studies from cerebrovascular patients we found lower prevalence of AComA non-visualization: 4% vs 7-40%. The prevalence of absent A1 segments in this study was 4%, at the lower limit of the reported range, and in particular lower as compared to the other CTA studies of patients with cerebrovascular disorders: 5.5-15%. The non-visualization of the PComA was reported more frequent in most of the CTA studies in patients with cerebrovascular diseases as compared to ours: 47-66% vs 41%. The absence of the P1 segment was 5.5% in or study, in line with the previously published data (3-10%).

The fact that CTA is not dependent of flow velocity as opposed to MRA and the better spatial resolution achieved by CTA might have contributed to the lower prevalence of non visualized AComA, A1 and PComA. However, a certain percentage of the absent segments in this study may be hypoplastic, bellow the resolution of CTA, as in autopsy studies absence was found rarely (0-3.5%), AComP aplasia being the most common.

#### 5. 1. 2. 2. Hypoplasia of the individual CoW segments

Fewer data were published on hypoplasia of the CoW components, mostly from CTA studies.

Comparing patients with control subjects lower percentage of AComA hypoplasia (4-11% vs 23%) and PComA hypoplasia (6-18% vs 38-41%) was demonstrated. In contrast, A1 hypoplasia showed a tendency towards higher percentages in the cerebrovascular group relative to healthy controls (8-24% vs 4-10%). In our investigation PComA hypoplasia was also less frequent among controls relative to the study group (31% vs 25%). Although with a little difference, the same applied to P1 hypoplasia (8.5% vs 7.5%). We might assume that in absence of significant ICA stenosis these segments, in particular the PComA, are not recruited as collaterals and remain small in calibre.

Comparing our study subjects with imaging studies from cerebrovascular patients, we found higher prevalence of AComA (28% vs 4-11%) and PComA hypoplasia (25% vs 6-18%). The frequency of A1 hypoplasia was below the lower limit of the reported range (7.5% vs 8-24%). The prevalence of P1 hypoplasia was in the reported range (7.5% vs 1-8%).

The higher detection rate of hypoplastic communicant arteries due to the better spatial resolution of a modern MD CT equipment relative to the 16-40 row scanners or the MRA techniques used by other investigators might partly account for this difference.

### 5. 1. 3. Clinical aspects of the radioanatomical approach

Discontinuity of the CoW in patients with ICA stenosis/occlusion was associated with higher risk of TIA and ischemic stroke. This is in agreement with the higher prevalence of brain ischemia found in our patients with severely compromised CoW (p=0.002). Our MRI substudy also showed significantly higher percentage in the composite of old and recent brain ischemia in subjects with incomplete CoW vs complete CoW (p=0.04). The high frequency of compromised circles suggests that our cohort of patients have fewer functional segments, which might hinder hemodynamic adaptation. The study

group and controls were significantly different in terms of 5 cardiovascular risk factors and coronary artery disease. The multivariate regression logistic analysis showed that ICA stenosis was the only independent predictor of CoW morphology (p<0.001). The higher frequency of ipsilateral A1 hypoplasia/non-visualization was positively associated to ipsilateral ICA stenosis of  $\geq$ 90% (p<0.001), also implying a correlation between carotid artery disease and hindered collateral recruitment.

## 5. 2. Clinical approach (correlation of INE and CoW morphology)

In our study cohort entirely complete CoW (3.5 %) was surprisingly rare and only one INE occurred in this subgroup. In subjects with at least one adequate collateral pathway, the odds to suffer a complication were not different from those with two complete ipsilateral semicircles. In 215 cases both collateral pathways proved to be insufficient and we encountered 5 strokes and 11 TIAs, which is a significantly higher complication rate as compared to those with at least one adequate collateral network.

Isolated MCA was an independent risk factor for INE, with odds three times as high as the other significant risk factor of INE, ie. preoperatively symptomatic ICA stenosis. Our results are concordant with other investigations, in which incomplete versus complete CoW were shown to have a statistically significant risk to develop carotid clamping intolerance/intraoperative TIA.

Cerebral blood flow can be maintained by the placement of a shunt, but routine or selective shunting, or routine non-shunting can have drawbacks. A meta-analysis showed a small difference in perioperative stroke rate between routine shunt (1.4%) and non-shunt use (2%). Regarding selective shunting, ischemia detection on test clamping may lead to prompt declamping with subsequent reclamping, increasing embolic risk, or to a delayed ischemia management with the test clamp left in place while the shunt is readied. Routine shunt use may be hazardous for patients not requiring a shunt, potentially resulting in thromboembolic complications or arterial injury. Eversion endarterectomy may have the advantage of lower embolisation rate due to the absence of any non-autologous material. Most surgeons in favour of the eversion technique do not routinely use a shunt, as shunt can only be inserted when the eversion is completed. Of the 34 patients without iMCA, eight had neurologic complications. The complication-free 26 subjects might have had sufficient secondary collaterals. Future research of the complex collateral network may provide a better understanding of stroke development and more personalized carotid revascularization strategies.

## 5. 3. Limitations

Some of the limitations of our study are the lack of comparison with digital substraction angiography (DSA) as reference of standard, the possible bias between the study and control groups, and the fact that the study group was limited to patients eligible for CEA (either asymptomatic ICA stenosis or symptomatic stenosis with TIA or minor ischemic stroke). CTA does not provide information on flow dynamics, nor on secondary collaterals, which is a further technical limitation. In some cases the non-visualization

of a CoW segment is in fact hypoplasia beyond the spatial resolution of CTA. The overall small caliber of the CoW elements precludes the direct assessment of intracranial atherosclerotic plaques either.

Further limitation is the external validity of the anatomic variances of the CoW. The main limitation of our study is that we cannot entirely exclude embolisation as a background cause of INEs.

### 6. Conclusions

CTA is a highly reproducible imaging method to evaluate CoW anatomy. It helps to detect those variants which predispose to cerebral ischemia and thus to tailor surgical or endovascular management of patients with extracranial atherosclerotic disease.

Distribution of CoW variants significantly differed between the study and control groups. CoW variants were frequent in or study group and significantly associated with cerebral ischemia proven by CT or MRI, or clinically by immediate neurologic complications following CEA.

Multiple incompleteness of the CoW on the surgical side carries an 11-fold risk of INEs after CEA with cross-clamping and no shunt protection. If iMCA is detected on preoperative CTA, routine shunting is recommended to prevent INEs.

## References

- 1. Varga A, Di Leo G, Mihály Z. (2019) Association of Circle of Willis Variants and Carotid Plaque Morphology with Cerebral Infarcts in Carotid Endarterectomy Subjects. In: ECR2019, doi:doi:10.26044/ecr2019/C-1137, European Society of Radiology
- 2. Varga A, Di Leo G, Banga PV, Csobay-Novak C, Kolossvary M, Maurovich-Horvat P, Huttl K. (2019) Multidetector CT angiography of the Circle of Willis: association of its variants with carotid artery disease and brain ischemia. Eur Radiol, 29: 46-56.
- 3. Banga PV, Varga A, Csobay-Novak C, Kolossvary M, Szanto E, Oderich GS, Entz L, Sotonyi P. (2018) Incomplete circle of Willis is associated with a higher incidence of neurologic events during carotid eversion endarterectomy without shunting. J Vasc Surg, 68: 1764-1771.

## List of publications

#### Publications related to the present thesis (cumulative IF 7.344)

#### articles

**Varga A**, Di Leo G, Banga PV, Csobay-Novak C, Kolossvary M, Maurovich-Horvat P, Huttl K. (2019) Multidetector CT angiography of the Circle of Willis: association of its variants with carotid artery disease and brain ischemia. Eur Radiol, 29: 46-56 (**IF: 4.101**).

Banga PV, **Varga A**, Csobay-Novak C, Kolossvary M, Szanto E, Oderich GS, Entz L, Sotonyi P. (2018) Incomplete circle of Willis is associated with a higher incidence of neurologic events during carotid eversion endarterectomy without shunting. J Vasc Surg, 68: 1764-1771 (**IF: 3.243**).

#### congress paper

**Varga A**, Di Leo G, Mihály Z. (2019) Association of Circle of Willis Variants and Carotid Plaque Morphology with Cerebral Infarcts in Carotid Endarterectomy Subjects. In 25th European Congress of Radiology (ECR 2019), https://epos.myesr.org/poster/esr/ecr2019/C-1137, European Society of Radiology.

#### Publications not related to the thesis

#### articles (in Hungarian)

**Varga A**, György B, Hüttl K. (2010) Az extracranialis artériák CT és MR angiográfiás vizsgálata. Vascularis Neurologia 2: 38-44.

*Varga A, Barsi P. (2016) A szuszceptibilitás leképezése a rutin agyi MRI-protokoll részeként? Példák a klinikai alkalmazásra. Magyar Radiológia Online 70:1-42.* 

#### **Congress papers**

Varga A, Suhai FI, Szilveszter B, A. B, Panajotu A, Jermendy A, Apor A, Merkely B, Maurovich-Horvat P. (2020) Association of antiplatelet or anticoagulant therapy with cerebral microbleeds in transfemoral aortic valve replacement (RETORIC substudy). In European Congress of Radiology (ECR 2020), https://epos.myesr.org/poster/esr/ecr2020/C-11271, European Society of Radiology.

**Varga A**, Di Leo G, Nagy AI, Suhai FI, Apor A, Kolossvary M, Panajotu A, Merkely B, Maurovich-Horvat P. (2018) Brain diffusion tensor imaging in patients with transcatheter aortic valve implantation: early results of the RETORIC study. In *European Congress of Radiology (ECR 2018)*, https://epos.myesr.org/poster/esr/ecr2018/C-1822, European Society of Radiology.